

## TREATED CASES • FIRST CLASS

Patient aged 6,5 years, mild skeletal class I, upper arch contraction associated with atypical swallowing.



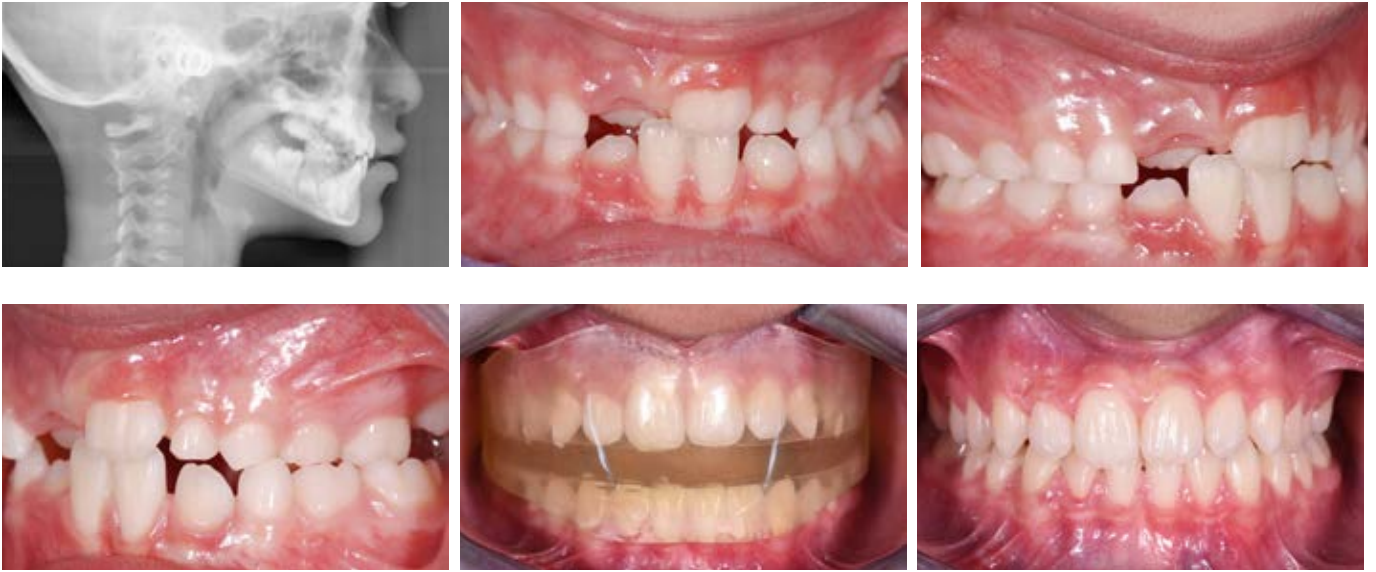

The therapy sequence consists of the following steps:

- elastodontic therapy with A.M.C.O.P. Integral F
- speech therapy
- second Elastodontic Step at 9/10 years with A.M.C.O.P. Integral F

